Colloidal Iron



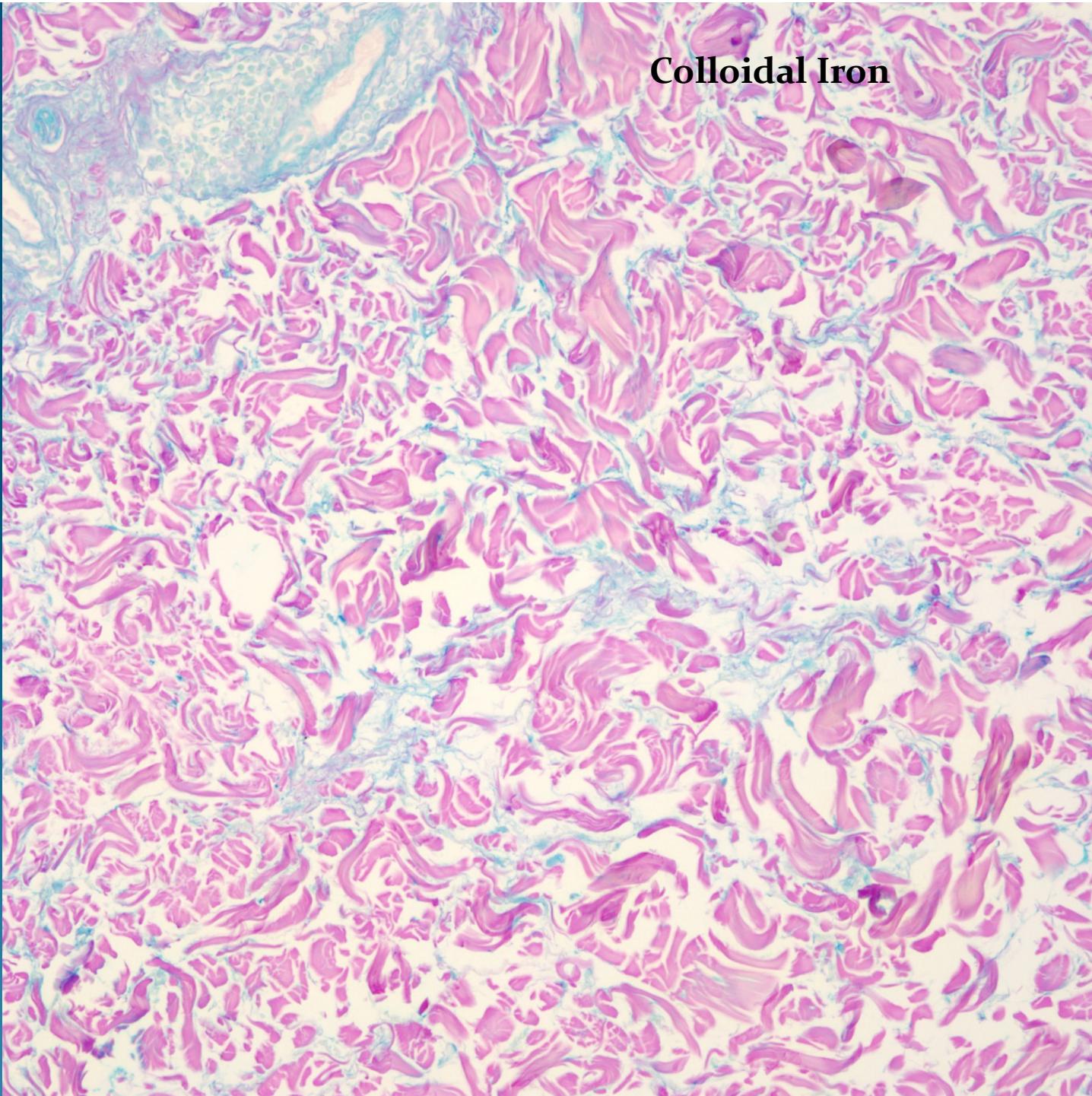

Tumid Lupus Erythematosus

Pearls



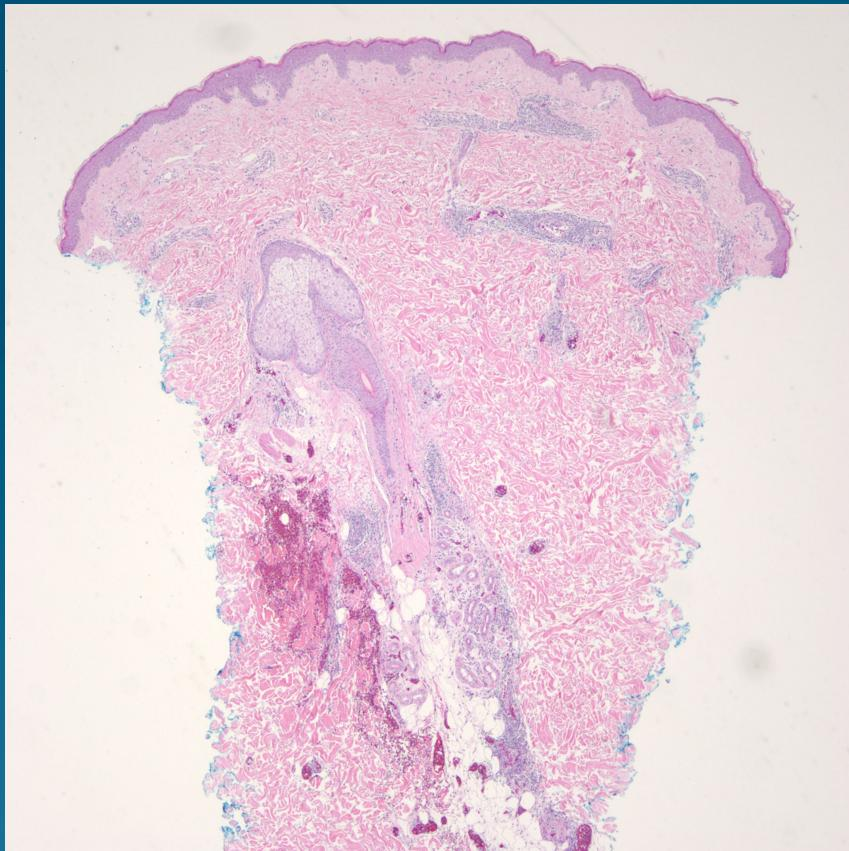

- Variable histopathology ranging from superficial and deep perivascular and periadnexal inflammatory infiltrate to variable interface changes
- Consistent increase in mucin as identified by mucin/colloidal iron stains